

American Journal of Interventional Radiology



GI/GU/Thoracic/Non-Vascular Interventions Case Report

Plastic biliary stent fracture: A rare complication of percutaneous biliary drain placement

Kurren A. Mehta¹, Paul S. Jowell², Joshua P. Spaete²

Department of Medicine, Duke University Medical Center, Division of Gastroenterology, Department of Medicine, Duke University Medical Center, Durham, North Carolina, United States.



*Corresponding author: Kurren Ash Mehta, Department of Medicine, Duke University Medical Center, Durham, North Carolina, United States.

kurren.mehta@duke.edu

Received: 04 August 2021 Accepted: 22 March 2022 Published: 14 April 2022

DOI

10.25259/AJIR_31_2021

Quick Response Code:



ABSTRACT

Stent placement at the time of endoscopic retrograde cholangiopancreatography (ERCP) is standard practice for biliary obstruction. While several complications can occur with an indwelling stent, stent fracture is rare. We present a case of plastic biliary stent fracture that occurred at the time of percutaneous biliary drain (PBD) placement as well as the successful endoscopic removal of the fractured stent. Stent fracture should be considered as a possible complication of PBD placement in patients with an indwelling biliary stent.

Keywords: Biliary stent fracture, Complication, Percutaneous biliary drain

INTRODUCTION

Endoscopic retrograde cholangiography with biliary stent placement is an accepted procedure used to relieve both malignant and benign biliary tract obstructions. This procedure is not without risks, and a number of complications have been previously described in the literature. [1] Bleeding, pain, pancreatitis, infection, and stent migration often present earlier, whereas stent obstruction due to tumor ingrowth or even viscus perforation can present as late complications. [2,3]

A less commonly reported complication is stent fracture, which has previously been described in both plastic and metal biliary stents. Stent fracture is a significant complication that should be addressed expeditiously given the risk for consequent biliary obstruction and cholangitis. [4-10] Although stent fracture is considered relatively rare, this complication is likely underreported due to challenges in detection, primarily in self-expanding metal stents (SEMSs). [9] There is similarly a paucity of information in the current literature regarding techniques for the removal of fractured biliary stents. [4,5]

Here, we report on a plastic biliary stent fracture that occurred during percutaneous biliary drain (PBD) exchange, and we describe an endoscopic approach used to successfully remove the stent fragments.

CASE REPORT

A 32-year-old male with known ulcerative colitis and primary sclerosing cholangitis was admitted with acute cholangitis 2 days following endoscopic retrograde cholangiopancreatography (ERCP) and left hepatic biliary stent placement.

This is an open-access article distributed under the terms of the Creative Commons Attribution-Non Commercial-Share Alike 4.0 License, which allows others to remix, transform, and build upon the work non-commercially, as long as the author is credited and the new creations are licensed under the identical terms. ©2022 Published by Scientific Scholar on behalf of American Journal of Interventional Radiology

ERCP had been completed before admission to evaluate for possible malignancy as cytology from brushings obtained 2.5 weeks earlier had revealed atypical cells. The right hepatic system was unable to be accessed at the time of ERCP due to significant stricturing. The upper bile duct and left hepatic duct (LHD) were balloon dilated, brushings were obtained, and one 7 French by 10 cm plastic stent (Cook Medical, Bloomington, Indiana) was placed into the left hepatic system.

On admission, a PBD (Cook Medical, Bloomington, Indiana) was placed by interventional radiology given inability to access the right hepatic duct (RHD) during the aforementioned ERCP. Given non-diagnostic cytology from his previous ERCP, the decision was made to obtain brushings from the RHD with PBD exchange to evaluate for cholangiocarcinoma. During the PBD exchange, the pigtail string remained within the patient after the catheter was removed over the guidewire. A 6 French dilator (Cook Medical, Bloomington, Indiana) was inserted over one of the ends of the pigtail string in an effort to free it, which was unusually difficult. The string was eventually freed with the use of the 6 French dilator, but fluoroscopy demonstrated that the indwelling left biliary stent had been fractured at the intra/extrahepatic juncture in the process [Figure 1a and b].

After a multidisciplinary discussion, it was felt that an attempt at endoscopic removal should be pursued to remove the fractured stent. The scout film demonstrated the fractured stent with the proximal end in the LHD and the distal end in the common bile duct. On inspection with the duodenoscope (Pentax, Tokyo, Japan), the distal end of the stent was noted to emerge from the major papilla along

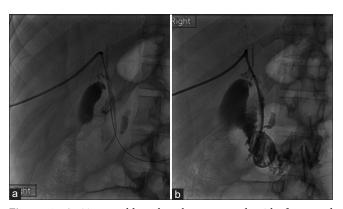

Figure 1: A 32-year-old male who presented with fever and abdominal pain and was found to have acute cholangitis 2 days following ERCP and left hepatic biliary stent placement. (a) Radiograph shows a dilator inserted over the end of the retained pigtail string to free it. (b) Radiograph shows a fractured left-sided biliary stent at the intrahepatic-extrahepatic juncture at the time of PBD placement. ERCP: Endoscopic retrograde cholangiopancreatography, PBD: Percutaneous biliary drain.

with the transhepatic drain. This was removed using a stent grabbing forceps. The LHD contained the proximal portion of the previously placed plastic biliary stent. The PBD was seen coursing through the right intrahepatic ducts to the duodenum. A long 0.035" Soft Jagwire (Boston Scientific, Marlborough, Massachusetts) passed successfully into the left intrahepatic branches. The biliary tree was swept with a 4 mm dilating balloon (Cook Medical, Bloomington, Indiana) starting at the left intrahepatic ducts after a retrieval balloon could not be advanced beyond the proximal portion of the fragmented stent. Several attempts at retrieval of the fragmented stent were made, but were unsuccessful. Attention was then turned to the PBD. A long 0.035" Jagwire (Boston Scientific, Marlborough, Massachusetts) was passed through the PBD into the duodenum. The retention string on the pigtail was cut and the drain was removed over the wire. The wire remained within the duodenum. The dilating balloon was again advanced into the left intrahepatic ducts proximal to the stent fragment, and the stent fragment was swept from the duct. Following completion of the ERCP, a new 8 French PBD catheter (Cook Medical, Bloomington, Indiana) was placed by interventional radiology over the maintained wire access in the right system [Figure 2a-e].

DISCUSSION

ERCP with biliary stenting is widely utilized to relieve both benign and malignant biliary tract obstructions. While numerous complications of biliary stenting have been described, stent fracture has only been described in a handful of cases, and only one prior case of a plastic stent fracture has been reported. [4-10] At present, no studies exist assessing differences in stent fracture risk between plastic stents and metal stents. In general, metal stents have lower risk of stent occlusion due to larger diameter, whereas plastic stents are more cost effective, but need replacement every 3 months due to the high risk of obstruction.^[1,4] Stent fracture as a whole may be underreported due to lack of awareness and difficulty in detection primarily in SEMS, as others have posited. [9] Stent fractures in SEMS have been thought to occur secondary to metal fatigue or polyurethane cover damage. [6]

Plastic biliary stent fracture secondary to manipulation during PBD exchange as seen in this case has not previously been reported, but should be considered as a possible complication. We describe removal with a 4 mm dilating balloon sweep after a retrieval balloon could not be advanced beyond the proximal stent fragment. Alkhiari et al. described an endoscopic technique for removal of a self-expandable metal stent using rat-tooth forceps.^[5] However, a purely endoscopic approach may not always be feasible. Dumonceau et al. reported failure to endoscopically remove the distal portion of a 10 French plastic biliary stent despite multiple attempts and the stent fragment had to be left in place.[4]

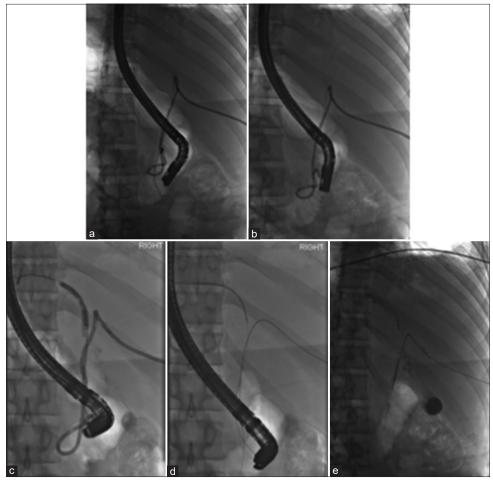

Figure 2: A 32-year-old male who presented with fever and abdominal pain and was found to have acute cholangitis 2 days following ERCP and left hepatic biliary stent placement. (a) Radiograph shows the distal portion of the fractured biliary stent in the CBD, while the proximal portion is seen in the LHD at time of ERC. (b) Radiograph shows the proximal portion of the fractured biliary stent in the LHD after the distal end was removed using a stent grabbing forceps. (c) Radiograph shows retrieval of the proximally migrated stent fragment with a 4 mm dilating balloon. (d) Radiograph shows successful removal of the fractured stent with the left- and right-sided wires in place. (e) Fluoroscopic image at completion of the procedure with percutaneous wire in place. ERCP: Endoscopic retrograde cholangiopancreatography, LHD: Left hepatic duct, CBD: Common bile duct.

CONCLUSION

We hope this report serves to increase awareness of fracture as a possible complication of PBD placement and exchange in patients with existing biliary stents. Further research may focus on factors including stent material, size, and placement, which are most likely to be associated with stent fracture so that this complication can be minimized in the future. We also hope that the endoscopic approach discussed in this report can guide future attempts at retrieval of stent fragments in patients with extensive biliary duct stricturing, should fracture occur.

Declaration of patient consent

The authors certify that they have obtained all appropriate patient consent.

Financial support and sponsorship

Nil.

Conflicts of interest

There are no conflicts of interest.

REFERENCES

- Catalano O, De Bellis M, Sandomenico F, de Lutio di Castelguidone E, Delrio P, Petrillo A. Complications of biliary and gastrointestinal stents: MDCT of the cancer patient. AJR Am J Roentgenol 2012;199:W187-96.
- Chun HJ, Kim ES, Hyun JJ, Kwon YD, Keum B, Kim CD. Gastrointestinal and biliary stents. J Gastroenterol Hepatol 2010;25:234-43.

- Schaafsma RJ, Spoelstra P, Pakan J, Huibregtse K. Sigmoid perforation: A rare complication of a migrated biliary endoprosthesis. Endoscopy 1996;28:469-70.
- Dumonceau JM, Kahaleh M, Terraz S. Inadvertent fracture of a plastic biliary stent during a combined percutaneousendoscopic procedure: A word of caution regarding selflocking pigtail biliary catheters. Cardiovasc Intervent Radiol 2007;30:153-4.
- Alkhiari R, Patel V, Cohen L. Spontaneous fracture of a covered self-expandable biliary metal stent and endoscopic technique for removal. Can J Gastroenterol Hepatol 2014;28:411-2.
- Joo KR, Paik CN, Chung WC, Lee KM, Yang JM. Fracture of self-expandable metal stent during endoscopic removal in benign biliary stricture. Clin Endosc 2013;46:95-7.
- Yoshida H, Mamada Y, Taniai N, Mizuguchi Y, Shimizu T, Aimoto T, et al. Fracture of an expandable metallic stent placed

- for biliary obstruction due to common bile duct carcinoma. J Nippon Med Sch 2006;73:164-8.
- Yoshida H, Tajiri T, Mamada Y, Taniai N, Kawano Y, Mizuguchi Y, et al. Fracture of a biliary expandable metallic stent. Gastrointest Endosc 2004;60:655-8.
- Zhou C, Wei B, Wang J, Huang Q, Li H, Gao K. Self-expanding metallic stent fracture in the treatment of malignant biliary obstruction. Gastroenterol Res Pract 2018;2018:6527879.
- 10. Sriram PV, Ramakrishnan A, Rao GV, Nageshwar Reddy D. Spontaneous fracture of a biliary self-expanding metal stent. Endoscopy 2004;36:1035-6.

How to cite this article: Mehta KA, Jowell PS, Spaete JP. Plastic biliary stent fracture: A rare complication of percutaneous biliary drain placement. Am J Interv Radiol 2022;6:5.